

Journal of Veterinary Diagnostic Investigation

<http://vdi.sagepub.com/>

Experimental interspecies transmission studies of the transmissible spongiform encephalopathies to cattle : comparison to bovine spongiform encephalopathy in cattle

Amir N. Hamir, Marcus E. Kehrli, Jr, Robert A. Kunkle, Justin J. Greenlee, Eric M. Nicholson, Jürgen A. Richt, Janice M. Miller and Randall C. Cutlip
J VET Diagn Invest 2011 23: 407
DOI: 10.1177/1040638711403404

The online version of this article can be found at:

<http://vdi.sagepub.com/content/23/3/407>

Published by:



<http://www.sagepublications.com>

On behalf of:



Official Publication of the American Association of Veterinary Laboratory Diagnosticians, Inc.

Additional services and information for *Journal of Veterinary Diagnostic Investigation* can be found at:

Email Alerts: <http://vdi.sagepub.com/cgi/alerts>

Subscriptions: <http://vdi.sagepub.com/subscriptions>

Reprints: <http://www.sagepub.com/journalsReprints.nav>

Permissions: <http://www.sagepub.com/journalsPermissions.nav>



Experimental interspecies transmission studies of the transmissible spongiform encephalopathies to cattle: comparison to bovine spongiform encephalopathy in cattle

Amir N. Hamir, Marcus E. Kehrli, Jr,¹ Robert A. Kunkle, Justin J. Greenlee, Eric M. Nicholson, Jürgen A. Richt, Janice M. Miller, Randall C. Cutlip

Abstract. Prion diseases or transmissible spongiform encephalopathies (TSEs) of animals include scrapie of sheep and goats; transmissible mink encephalopathy (TME); chronic wasting disease (CWD) of deer, elk and moose; and bovine spongiform encephalopathy (BSE) of cattle. The emergence of BSE and its spread to human beings in the form of variant Creutzfeldt-Jakob disease (vCJD) resulted in interest in susceptibility of cattle to CWD, TME and scrapie. Experimental cross-species transmission of TSE agents provides valuable information for potential host ranges of known TSEs. Some interspecies transmission studies have been conducted by inoculating disease-causing prions intracerebrally (IC) rather than orally; the latter is generally effective in intraspecies transmission studies and is considered a natural route by which animals acquire TSEs. The “species barrier” concept for TSEs resulted from unsuccessful interspecies oral transmission attempts. Oral inoculation of prions mimics the natural disease pathogenesis route whereas IC inoculation is rather artificial; however, it is very efficient since it requires smaller dosage of inoculum, and typically results in higher attack rates and reduces incubation time compared to oral transmission. A species resistant to a TSE by IC inoculation would have negligible potential for successful oral transmission. To date, results indicate that cattle are susceptible to IC inoculation of scrapie, TME, and CWD but it is only when inoculated with TME do they develop spongiform lesions or clinical disease similar to BSE. Importantly, cattle are resistant to oral transmission of scrapie or CWD; susceptibility of cattle to oral transmission of TME is not yet determined.

Key words: Bovine spongiform encephalopathy; cattle; chronic wasting disease; prion diseases; PrP immunohistochemistry; PrP Western blot; spongiform encephalopathy; transmissible mink encephalopathy; variant Creutzfeldt-Jakob disease.

Introduction

Transmissible spongiform encephalopathies (TSEs) are fatal neurologic diseases that affect several mammalian species including human beings. Four animal TSE agents have been reported: scrapie of sheep and goats; chronic wasting disease (CWD) of deer, elk, and moose; transmissible mink encephalopathy (TME) and bovine spongiform encephalopathy (BSE). In comparison with contagious bacterial, viral, and parasitic infectious diseases, TSEs typically do not present with high morbidity or mortality in livestock, wildlife, or human populations. The TSEs, however, remain important because of public health and international or domestic trade issues involving movement of animals. In response to the discovery of BSE, governments around the world began investing in research to determine the origin of BSE and the host range of the recognized TSEs. The prevailing theory at the time of the BSE discovery was that it had resulted from

transmission of scrapie from sheep to cattle.¹¹³ Once the original interspecies transmission event had occurred it was then amplified by the subsequent feeding of meat and bone meal (MBM), a supplement that normally contains central nervous system (CNS) tissues, which inevitably became contaminated with CNS tissues from BSE affected cattle.

From the Virus and Prion Research Unit, National Animal Disease Center, U.S. Department of Agriculture, Agricultural Research Service, Ames, IA (Hamir, Kehrli, Kunkle, Greenlee, Nicholson, Richt, Miller, Cutlip); current address: M. D. Anderson Cancer Center, Department of Veterinary Medicine and Surgery, Houston, TX (Hamir); current address: College of Veterinary Medicine, Kansas State University, Manhattan, KS (Richt).

¹Corresponding Author: Marcus E. Kehrli, Jr, Virus and Prion Research Unit, National Animal Disease Center–USDA–Agricultural Research Service, 1920 Dayton Avenue, PO Box 70, Ames, IA 50010. marcus.kehrli@ars.usda.gov

Such practice precipitated more BSE cases, thus resulting in greater volumes of contaminated MBM supplement assisted by growing inventories of contaminated MBM prior to its discovery. To test the hypothesis that BSE arose from scrapie or another animal prion disease, several experimental interspecies transmission studies have now been completed and reported. Collectively, some interesting observations have emerged and the findings of the studies conducted to date are summarized herein.

Etiology and types of animal transmissible spongiform encephalopathies

The TSEs, a class of progressive and fatal neurodegenerative diseases, are caused by accumulation of abnormally folded disease-associated prion protein (PrP^d).⁸² Prion (proteinaceous infectious particles; pronounced pree-on) was the term given for this unique agent when it was defined as the cause of scrapie.⁸¹ Infectious prions are composed largely of chromosomally encoded proteins that have undergone a conformational change such that the new altered conformation is capable of causing a conformational change in additional molecules of the normal prion protein. In all TSEs the normal cellular isoform of the prion protein (PrP^C) undergoes a conversion to a relatively protease-resistant isoform (PrP^{Res}). The disease-associated conformation of the protein is also referred to as PrP^{Sc} (denoting the association with scrapie) and PrP^d (indicating the disease-associated form), as well as, PrP^{CWD}, PrP^{BSE}, and PrP^{TME} denoting the host origin, or PrP^{TSE} as a species neutral designation.¹⁴ For the purposes of the current review, when referring to the disease-associated form of PrP for BSE, CWD, scrapie, and TME, the abbreviation PrP^d will be used. Such abbreviation also eliminates the potential misconception that all PrP^{Res} are capable of causing a prion disease¹¹⁸ and that only PrP^{Res} is causing disease.⁵⁷

It is critical to understand that not all forms of prions are associated with disease. The PrP^C is present in all mammals as a host cellular protein whose normal physiological function is not completely understood but is purported to play roles in metal homeostasis, neuroprotective signaling, cellular responses to oxidative stress and as a mediator of amyloid β oligomer induced synaptic dysfunction.⁶⁵ The bovine prion protein (*PRNP*) gene encodes PrP^C as an approximately 265 amino acid polypeptide with significant sequence homology among mammalian species. In its normal glycosylphosphatidylinositol (GPI)-anchored membrane bound form, bovine PrP^C is processed by host cells at both the amino and carboxyl termini, resulting in an approximately 220 amino acid protein that is typically linked to cells by a GPI anchor that associates with detergent-resistant membranes or rafts.^{4,21}

The concept of an infectious protein contradicts much of what is typically understood about infectious diseases. According to the protein only hypothesis, PrP^d can convert PrP^C to the PrP^d conformation. While controversy has surrounded the protein only hypothesis, recent results indicate that bacterially derived recombinant PrP may be folded to a disease-causing conformation in vitro, thus providing strong support for the concept of an infectious protein.⁶⁷ The PrP^C to PrP^d conversion process is believed to be purely a 3-dimensional structural alteration, where the largely unstructured regions of PrP^C adopt the PrP^d conformation, containing substantially higher β -sheet content.⁸² Such structural change underlies the disease process and gives rise to enhanced resistance to proteolysis, an important aspect of most current diagnostic methods. The PrP^d accumulates in specific tissues of an affected host, eventually leading to neurodegeneration and disease. The following is a brief description of the different naturally occurring animal TSEs in their natural hosts as a basis of comparison for the description of experimental transmission studies of naturally occurring TSEs into cattle.

Scrapie in sheep and goats

Scrapie of sheep and goats was the first spongiform encephalopathy for which transmissibility was demonstrated. The disease was initially reported in the 1700s and to date there is no evidence supporting the transmissibility of scrapie to human beings.^{84,90} Clinical signs begin with impaired social behavior, restlessness, and nervousness. As the disease progresses, the condition of the animal deteriorates. The scratching behavior associated with the name of the disease may result in loss of wool in a small area or perhaps even an entire side of the body. Ultimately, ataxia may become pronounced, and the sheep become highly agitated by even minor stress.⁸⁴ In a clinically affected animal, common neuropathologic lesions in the brain include spongiform change (vacuoles in neurons and neuropil) and astrogliosis.⁸⁴

Following exposure, PrP^d often accumulates in lymphoid tissues before spreading to the CNS.³² In clinically diseased sheep, there is widespread PrP^d accumulation within tingible body macrophages and in follicular dendritic cells of secondary lymphoid follicles.⁶⁰ Studies in scrapie-affected sheep have identified several types of retinal cells including Müller glia,³⁶ retinal bipolar neuronal cells, and a subset of retinal ganglion cells affected by PrP^d accumulation.⁹⁶ Further, these cell type-specific changes are associated with abnormalities in retinal function in sheep with clinical disease.⁹⁵ In sheep, following oral exposure, PrP^d crosses the intact intestinal barrier at the level of the enterocytes and passes rapidly into lymph and blood. These initial steps are identical in susceptible

and resistant sheep; however, only in susceptible sheep has PrP^d accumulation been shown to subsequently take place in lymphoid structures (particularly in association with follicular dendritic cells).^{2,33,46–49,58,80}

An atypical scrapie strain was first discovered in Norway⁸ in 1998 and subsequently in many European countries with active scrapie surveillance programs and in the United States. The PrP^d deposition in atypical scrapie cases occurs predominantly in the cerebellum rather than the medulla oblongata as seen in classical sheep scrapie, and has not yet been detected in lymphoid tissues. The PrP^d molecule of atypical scrapie is relatively sensitive to proteinases, resulting in discrepant diagnostic test results depending on the test method used.⁶ Atypical scrapie cases are sometimes identified in sheep with genotypes considered resistant to classical scrapie.⁶⁶ Because the disorder is typically detected in only one sheep in a flock and is usually found in older animals, a sporadic etiology (i.e., spontaneous occurrence or *de novo* pathogenesis) has been suggested.^{35,50} Supporting the concept of a sporadic occurrence is the long held categorization of certain forms of CJD having a sporadic etiology and recent evidence that abnormally folded prions can arise *de novo* in experimental systems.³¹

Chronic wasting disease of cervids

Naturally occurring CWD has been documented in mule deer (*Odocoileus hemionus hemionus*), black-tailed deer (*Odocoileus hemionus columbianus*), white-tailed deer (*Odocoileus virginianus*), Rocky Mountain elk (*Cervus elaphus nelsoni*) and moose (*Alces alces shirasi*).^{3,115} The disease was first recognized in a captive population of mule deer at the Colorado Division of Wildlife Foothills Wildlife Research Facility in Fort Collins during 1967, although identification of the disease as a TSE did not occur until 1978.^{84,115} Chronic wasting disease can be spread horizontally with an efficiency sufficient to sustain local persistence of CWD in natural populations⁷⁴ and no defined route of transmission has been determined to date,⁷⁵ although urine, feces, saliva, velvet, lymphoid tissues and blood of CWD-affected animals have been found to carry PrP^d. Recent studies report experimental transmission via saliva and blood is possible.⁷³ Testing of hunter-harvested animals indicates that between approximately 1% and 20% of animals in free ranging deer populations in endemic areas may be affected. Natural transmission may be associated with prions shed in saliva followed by oral uptake during deer-to-deer social interactions or contamination of grazing areas.⁷⁶ The most prominent clinical sign of CWD is the basis for its name, namely progressive debilitation and eventual emaciation. Some animals may show hypersalivation and difficulty swallowing; elk, in particular, exhibit ataxia and tremors.¹¹⁵ However, reports of carnivorous behavior of deer consum-

ing cervid entrails left behind by hunter harvest of deer or natural causes merits further investigation as a potentially significant factor in horizontal transmission between cervids (Pete Squibb, Consultant Wildlife Solutions LLC, Pottersville, Michigan, personal communication). The most widely accepted hypothesis at this time is that CWD may have originated from an interspecies transmission of scrapie. It is worth noting that experimental transmission of scrapie into elk via IC inoculation is clinically and neuropathologically indistinguishable from CWD with currently available experimental methods.⁴⁴

Bovine spongiform encephalopathy in cattle

Shortly after the first identification of what was ultimately termed BSE in British cattle in 1986,¹⁰⁸ it was recognized that a new neurologic disease of cattle had arisen with striking similarities to scrapie.¹¹⁰ More than 180,000 positive BSE cases have been diagnosed in the United Kingdom to date. Moreover, different BSE phenotypes have been reported that include classical (C-type) BSE, H-type BSE, and L-type BSE, with the H- and L-type designations owing to the higher or lower apparent molecular mass profiles of the nonglycosylated PrP^d band in a Western blot.^{10,16,20} The C-type BSE was the first recognized and is an orally acquired, chronic degenerative prion disease of cattle affecting the CNS. Epidemiological studies suggest dietary protein supplements, in particular MBM containing CNS tissues with PrP^d, as the source of the outbreak in Great Britain.¹¹⁰ Evidence from studies in Britain has not detected vertical¹¹² or horizontal transmission of BSE between cattle (including an absence of evidence for transmission from purportedly “contaminated” pastures).⁶¹ Affected animals display changes in temperament, abnormal posture, incoordination and difficulty in rising, decreased milk production, loss of body weight despite continued appetite and abnormal responses to environmental stimuli.^{89,111} The average incubation period for C-type BSE is approximately 4–6 years, and all affected animals succumb to the disease.⁶² Following the onset of clinical signs, the animal's condition deteriorates until it either dies or is destroyed. Such clinical progression usually takes from 2 weeks to 6 months. Most cases in Great Britain occurred in dairy cows between 3 and 6 years of age with the highest susceptibility being in the first 6 months of life; adult cattle were at relatively lower risk of developing C-type BSE.¹

The brains from cattle clinically affected with C-type BSE have a consistent pattern of pathological tissue alterations,⁹² which include vacuolation of neuronal perikarya and neurites, most noticeable in the medulla oblongata at the level of the obex.⁵⁶ Immunohistochemical detection of PrP^d is predominantly recognized in the brainstem of C-type BSE cases with mainly granular and linear patterns of

staining in both intraneural and perineuronal tissues of the hypoglossal nucleus, dorsal motor nucleus of the vagus, nucleus of the solitary tract, nucleus of the spinal tract of the trigeminal nerve, reticular formation and in the olivary nucleus (Chiara Porcario, et al., submitted to BMC Vet Res). In BSE-affected cattle, PrP^d also accumulates in the retina,^{13,89} the most rostral and accessible portion of the CNS. Tissues with apparent lower BSE infectivity levels have been reported for some peripheral nerves and distal ileum of experimentally diseased cattle,¹⁰² and occasionally in the tonsil, nictitating membrane, and bone marrow.¹⁰⁶ Infectivity assays confirm these occasional findings and demonstrate PrP^d in the enteric plexi of the distal ileum of experimental orally inoculated cattle.¹⁰⁹ Reports of PrP^d in extraneural tissues need to be interpreted with caution since the possibility exists that the detected PrP^d may actually be associated with nerve cells or innervation of that tissue⁷⁸; recent reports with transgenic mouse bioassays of bovine tissues reveal a restriction of infectivity to the nervous system in clinically diseased BSE cattle.¹⁷ Although it has been tested by various detection methods, infectivity has not been demonstrated in milk or blood of cattle with natural or experimental BSE.

Most experimental transmission studies on BSE in cattle have been reported from Europe^{17,105,106,109} and provide the basis for disease pathogenesis and tissue distribution of BSE infectivity using tissues and organs from cattle orally dosed with high amounts (approximately 100 g) of BSE-affected CNS material. Infectivity levels of various tissues obtained from such studies were then tested by bioassays in wild-type or bovinized transgenic mice or in cattle as recipient hosts.¹⁷ Results obtained from these studies provide the current basis for the tissues with known BSE infectivity and therefore are included as specified risk materials to be removed at slaughter in many countries around the world.

Atypical bovine spongiform encephalopathy cases: H-type and L-type BSE

Bovine spongiform encephalopathies with molecular profiles different from that of C-type BSE have been reported since 2004 by investigators from several countries. To date, 2 molecular types of atypical BSE have been described, and a summary was published on the Internet in 2007 by the Spongiform Encephalopathy Advisory Committee (<http://www.seac.gov.uk/statements/newforms-bse.htm>). One molecular type is the L-type, which has been found in cattle in Italy,²⁰ Japan,¹¹⁷ Germany,¹⁶ Belgium,²⁷ and Canada.²⁸ Western blot analysis demonstrates the L-type form to have a lower molecular mass of the unglycosylated PrP^d isoform when compared with C-type BSE. The second type of atypical BSE is the H-type, character-

ized by Western blot analysis to have a higher molecular mass of the unglycosylated isoform. To date, the H-type has been described in cattle from France,¹¹ Germany,¹⁶ Japan,¹⁰¹ the Netherlands,⁵⁵ Poland,⁵⁵ Switzerland,¹⁰³ the United Kingdom⁹⁹ and the United States.⁸⁶ The unusual molecular phenotype of the H-type BSE cases was characterized by 1) a higher molecular mass of the unglycosylated PrP^d isoform, 2) a strong labeling of all 3 PrP^d polypeptides (unglycosylated, monoglycosylated and diglycosylated isoforms) with the PrP-specific monoclonal antibodies 6H4 (amino acid epitope consisting of DYEDRYRE) and P4 (amino acid epitope consisting of GGGWGQGGTHGQWNK), and 3) a glycoform profile with a less prominent diglycosylated PrP^d isoform (French and U.S. cases). Some, but not all H-type BSE cases were positive by immunohistochemistry (IHC) because in some cases tissues were not available for immunohistochemical testing. In contrast, L-type cases were characterized by 1) a lower molecular mass of the unglycosylated PrP^d isoform, 2) a strong labeling of all 3 PrP^d polypeptides with the PrP-specific monoclonal antibody 6H4 but not P4, and 3) a glycoform profile with a monoglycosylated PrP^d band at least equally as intense as the diglycosylated PrP^d isoform. Epitope mapping with monoclonal antibodies as mentioned above is used as one tool to differentiate TSE strains by IHC^{57,59} and Western blot.¹⁰⁰

Until these recent atypical BSE reports, BSE has been shown to be very consistent and uniform in appearance, even after transmission to other species. There are several hypotheses proposed to explain atypical BSE cases.¹¹ One theory proposes that there are variants of BSE with different molecular features in cattle; a second theory proposes that cattle may have been affected by another TSE (e.g., scrapie or CWD); a third theory proposes that a rare sporadic or genetic form of TSE disease could exist in cattle as described for human TSEs. Recently a new *PRNP* allele (E211K)⁸⁵ was reported in a cow with H-type BSE indicating a possible genetic form of BSE that is heritable.⁷⁷ Research on atypical BSE, first reported in 2004,¹¹ has investigated intra- and interspecies transmissibility, influence of host genotype, PrP^d tissue distribution, and incidence rate of atypical BSE.* Both H- and L-type BSE cases have occurred in different breeds and *PRNP* genotypes. The majority of cases were in older cattle (>10 yrs of age) and very few of the animals had typical clinical signs of C-type BSE. Importantly, experimental transmission of selected H- and L-type BSE cases, into cattle, mice, and nonhuman primates has been reported.^{7,16,18,23,63,68}

Relatively less is known about the histopathological and immunohistochemical characteristics of atypical BSE. Microscopic examination of L-type BSE cases revealed prion deposition in the brain that differed in distribution from C-type BSE cases and included amyloid plaques and increased PrP^d immunoreactivity in the olfactory bulbs,¹⁹ although PrP^{Res} immunoreactivity has been detected by

*References 6, 9, 15, 16, 18, 23, 55, 63, 68, 77, 79, 85, 93

Western blot in olfactory bulbs of cattle with C-type BSE.¹⁰⁴ The investigators designated this newly identified disease phenotype “bovine amyloidotic spongiform encephalopathy” or BASE.²⁰ The morphological PrP^d deposition of BASE cases differed from that observed in C-type BSE cases: relatively few deposits were found in the obex region but much more occurred in the more rostral structures of the brain, namely in the thalamus and the olfactory bulb. The PrP^d-positive deposits were predominantly in the form of amyloid-like plaques.²⁰ The latter has been reported for TSEs in human beings, but not for BSE in cattle. Less is known about the microscopic appearance of H-type BSE, but recent unpublished findings (Chiara Porcario, et al., submitted to BMC Vet Res) comparing the Italian and the U.S. IHC confirmatory methods for BSE differentiated the different phenotypes (C-, H-, and L-type BSE) as each appearing to be characterized by distinctive features of PrP^d deposition. Granular and linear tract PrP^d deposits were a distinct feature of C-type BSE cases, whereas intragial and intraneuronal PrP^d deposition appeared as the most representative trait of H-type BSE as reported previously,¹⁶ and the presence of PrP^d deposits organized as plaques was a distinguishing hallmark of L-type BSE (BASE) cases, also as previously reported with a preferential distribution in more rostral brain regions.^{18,20}

Transmissible mink encephalopathy

Transmissible mink encephalopathy has been sporadically identified in ranch-raised mink (*Neovison vison*). It was first documented in Wisconsin in 1947²⁹ and the last reported outbreak in the United States was in 1985.⁷⁰ Like BSE, TME is a food borne disease that has been experimentally transmitted to a variety of animal species, including cattle, sheep, goats, monkeys, hamsters, mink, American sable (pine marten), beech marten, skunks, ferrets, and raccoons.^{29,30} Reported histopathological findings in mink with TME indicate detectable lesions limited to the CNS with microvacuolation of the gray matter, reactive astrocytosis in the cerebral cortex, and neuronal degeneration.⁶⁹ Microscopic lesions were reported as a scrapie-like spongiform encephalopathy, which preceded clinical disease by approximately 6 weeks.⁶⁹ Weeks before microscopic lesions were visible, ultrastructural alterations were recognized when assessed by electron microscopy and included loss of normal ultrastructure of nerve endings, larger dendritic segments, and variously shaped vesicles and vacuoles in the neuropil.¹¹⁹ A review of published literature on TME found no descriptions of PrP^d distribution patterns in mink as studies in mink were completed prior to development of current diagnostic methods including IHC and Western blotting. Moreover, the lack of natural cases of TME for the past several decades and the advent of the hamster model⁸³ made the mink a less desirable animal model for study. The origin

of TME is unknown, but it is speculated to have been derived from sheep scrapie or from an unknown TSE in cattle.^{70,71}

Experimental interspecies transmission of transmissible spongiform encephalopathies into cattle

Experimental scrapie transmission to cattle

During the 1990s the possibility that U.S. strains of sheep scrapie might cause BSE following transmission to cattle was assessed experimentally through both IC and oral inoculations. Intracerebral inoculations resulted in a 100% transmission of a prion disease to cattle between 14–18 months following inoculation.²⁶ A separate study using multiple simultaneous routes of inoculation (including IC) found only 20–40% transmission depending on the source of inoculum and a longer incubation period of 24–48 months following inoculation.²² Although the affected cattle exhibited anorexia, weight loss, leg and back stiffness, incoordination, and rear leg weakness eventually leading to severe lethargy and ataxia, they did not show signs of hyperactivity, one of the characteristic clinical signs of BSE. To differentiate scrapie in cattle from BSE, there was no microscopic evidence of spongiform changes in the scrapie-affected cattle. Neuropathological changes were not present in the CNS of scrapie-affected cattle whereas spongiform changes are usually observed in clinical BSE cases.⁹¹ Immunoreactivity for PrP^d in scrapie-affected cattle was observed predominately in neuronal cell bodies with relatively little accumulation in the neuropil,^{25,26} in contrast to BSE where there is a diffuse distribution of PrP^d in the CNS.⁹¹ Following oral ingestion of the scrapie agent, cattle did not develop symptoms of neurological disease nor did they develop spongiform lesions nor PrP^d deposits in the CNS after eight years post inoculation.²⁴ Such experiments demonstrate that IC inoculation of the U.S. scrapie agent into cattle results in a disease with clinicopathologic hallmarks that differ significantly from cattle with BSE.

Whereas oral BSE inoculation into cattle is a highly efficient means of transmission,¹⁰⁷ this is not the case for scrapie.²⁴ Despite the proposed linkage of the BSE epidemic initiation to scrapie,¹¹⁴ scrapie isolates from U.S. sheep could only be transmitted to cattle by IC inoculation, and the pathology and clinical disease differed from both BSE in cattle and scrapie in sheep.^{25,26} The results were later corroborated by inoculation of cattle with scrapie isolates from the United Kingdom.⁶⁴ Therefore, current experimental evidence from scrapie transmission studies into cattle does not support the hypothesis that the U.K. BSE epidemic originated from feeding of scrapie PrP^d to cattle. However, no experimental transmission studies of atypical scrapie into cattle have been reported to date.

Experimental chronic wasting disease transmission to cattle

The recognition of CWD¹¹⁶ in captive and free-ranging cervids in the United States raised questions about the possible transmissibility of such agent to other ruminant species that may contact affected cervids or their carcasses on pasturelands or farms. In 2001, preliminary findings of IC inoculation of cattle with the CWD agent from mule deer tissue were published.³⁷ Although brains of the animals showed no significant histopathologic changes, PrP^d was detected by IHC and Western blot, indicating that amplification of the abnormal CWD prion had occurred. In cattle inoculated with CWD, the consistent and sentinel finding of localization of PrP^d to multifocal and distinct aggregates confined to glial cells and associated neuropil clearly distinguished this IHC pattern from that seen in scrapie- and BSE-affected cattle, and for that matter, any other TSE. Another distinct feature of the distribution of immunoreactivity for PrP^d in CWD of cattle was the infrequent finding of small ($\leq 40\ \mu\text{m}$) plaques in the cerebrum. Although the characteristic pattern of distinct multifocal aggregates of PrP^d predominated, in some white-tailed CWD inoculated cattle labeling in obex and midbrain appeared as coalescing foci. Unlike BSE- and TME-inoculated cattle, PrP^d labeling of retina was not present.^{38,45} On the other hand, in an ongoing study, none of the cattle given the same inoculum orally (50 g of pooled brain/animal) have shown any evidence of prion disease up to 9 years after inoculation.¹¹⁵

In contrast to the current authors' first study,³⁸ which demonstrated a low attack rate of mule deer CWD upon first passage, subsequent IC inoculation of mule deer CWD passed once in cattle (i.e., cattle-adapted mule deer CWD), showed clinicopathological findings (similar to first passage) in all inoculated cattle within 16.5 months postinoculation.³⁹ This increased attack rate with shorter incubation periods may indicate adaptation of the mule deer CWD agent to the new cattle host. However, it could also be argued that the inoculum used for the primary passage simply had a lower infectivity titer than that used for the second passage.³⁷⁻³⁹ Recent findings of IC inoculation of CWD from white-tailed deer into cattle showed that the white-tailed deer inoculum had a higher attack rate (86%) in cattle than the mule deer CWD inoculum used previously; however, microscopic lesions typical of BSE were still not observed.⁴⁵ While cattle inoculated with CWD from white-tailed deer and mule deer CWD had similar Western blot molecular profile results, there was no change between first and second passage of mule deer CWD in cattle.³⁹

A recent study (Greenlee JJ, Nicholson EM, Kunkle RA, Hamir AN: 2009, Susceptibility of cattle to first-passage intracerebral inoculation with chronic wasting disease agent

from elk. *In*: Proceedings of the American College of Veterinary Pathologists Annual Meeting, p. 1058) assessing transmissibility of CWD derived from elk to cattle also found a low rate of transmission. Clinical signs of poor appetite, weight loss, circling, and bruxism occurred in 2 out of 16 cattle at 16 and 17 months post-inoculation. No spongiform lesions were detected; however, in the 2 diseased cattle, PrP^d was detected and confined to the CNS and was similar in distribution to cattle inoculated with CWD from mule deer with the most prominent immunoreactivity in midbrain, brainstem, and hippocampus with lesser immunoreactivity in the cervical spinal cord. The lack of spongiform lesions in any of the IC CWD-inoculated cattle (first or second passage of mule deer CWD) and no change in PrP^d deposition patterns suggests the differences in attack rate between elk CWD, mule deer CWD, and white-tailed deer CWD upon first passage are likely a difference in interspecies transmission susceptibility (i.e., a species barrier), although differences in infectivity titer of each inoculum cannot be excluded. Additional studies are required to fully assess the potential for cattle to develop CWD through a more natural route of exposure, but the cumulative evidence, thus far, of the lack of spongiform lesions and the differences from BSE in PrP^d distribution after IC inoculation, along with no evidence of transmission following oral exposure, suggests that risk of transmission through routes other than IC is low.

Experimental transmissible mink encephalopathy transmission to cattle

In 1995, 3 different sources of TME were tested in cattle and in all instances the animals developed clinical disease and severe spongiform encephalopathy.⁸⁸ The spongiform changes and astrocytic responses were considered more pronounced than those of natural BSE, but similar to the pathology observed after experimental IC BSE inoculations. This work confirmed an earlier report of TME transmission to cattle,⁷⁰ which lent strength to the proposal that TME outbreaks in the United States were caused by contaminations of feed with a TSE agent present in "downer" cows. This hypothesis was also partially supported by subsequent experiments that showed that the BSE agent produced spongiform encephalopathy in mink after oral exposure.⁸⁷ However, clinical signs and histopathologic lesions were reported to be distinguishable from natural TME.⁸⁷ Subsequent IC inoculations of cattle with first and second cattle-passaged TME confirmed the earlier findings and also described for the first time the immunohistochemical and Western blot characteristics (lower molecular weight of cattle-adapted TME vs. C-type BSE by Western blot) of the accumulated PrP^d, which indicated further similarities between TME and BSE in cattle⁴⁰ and accentuated their dissimilarities from experimental scrapie and experimental CWD in cattle. A 2007 study lends further to the relationship

Table 1. Differential diagnostic features of naturally occurring transmissible spongiform encephalopathies in cattle versus experimental intracranial transmission of scrapie, chronic wasting disease, or transmissible mink encephalopathy to cattle.*

Naturally occurring cases of BSE			Experimental interspecies transmission		
C-type BSE	H-type BSE	L-type BSE	Cattle scrapie	Cattle CWD	Cattle TME
Clinical signs					
Abnormal motor nerve control coupled with changes in temperament; including nervousness or aggression, abnormal posture, incoordination, and difficulty in standing.	Variable, from no symptoms to nonspecific signs of ataxia and recumbency.	Variable, from no symptoms to nonspecific signs of ataxia and recumbency. In BASE cases, fasciculations of gluteal muscles, depression, including low head carriage and decreased alertness.	Lethargy.	Nonspecific, depressed.	Abnormal motor nerve control coupled with changes in temperament; including nervousness or aggression, abnormal posture, incoordination, and difficulty in standing.
Spongiform lesions					
Yes, vacuolation of neuronal perikarya and neuritis.	Yes, neuropil and scattered neuronal vacuolation.	Yes, typical spongiosis and gliosis; more severe involvement of central gray matter and rostral colliculus observed in BASE cattle.	No.	No.	Yes, severe and diffuse vacuolation in neuropil of colliculus and obex; occasionally present in obex neuronal cytoplasm.
PrP^d distribution					
Diffuse; neuropil predominantly in brainstem, granular and linear patterns in intraneural and perineuronal tissues.	Typically intragial and intraneuronal deposition of PrP ^d .	PrP ^d deposits organized as plaques; preferential distribution in more rostral brain regions.	Predominately in neuronal cell bodies with relatively little accumulation in the neuropil.	Multifocal and distinct aggregates confined to glial cells and associated neuropil.	Diffuse punctate and coarse granules involving most areas of neuropil in brain and spinal cord; occasional perineuronal staining; rare intracytoplasmic staining of neurons.
Molecular phenotype of PrP^d					
Normal MW	High MW	Low MW	Normal MW	Low MW	Low MW
Age of natural disease onset					
Typically 4–6 yrs	Older cattle, typically >10 yrs	Older cattle, typically >10 yrs	EIO	EIO	EIO

*BSE = bovine spongiform encephalopathy; C-type = classical; H-type = higher apparent molecular mass; L-type = lower apparent molecular mass; CWD = chronic wasting disease; TME = transmissible mink encephalopathy; PrP^d = disease-associated prion protein; BASE = bovine amyloidotic spongiform encephalopathy; MW = molecular weight; EIO = experimental inoculations only.

between TME and L-type BSE, where in an ovine transgenic mouse model, cattle-passaged TME presented with the same phenotypic characteristics as atypical L-type BSE.⁵ With TME in cattle, the predominant pattern of immunohistochemical labeling was diffuse, evenly distributed, punctate and coarse granules that involved most areas of the neuropil. Perineuronal labeling of PrP^d was regularly noted, in contrast to its non-presence in scrapie- and CWD-inoculated cattle. However, to the authors' knowledge, experimental studies investigating the oral route of transmission of TME to cattle have as yet not been conducted.

Host species exerts influence over PrP^d tissue distribution

A consistent finding from the experimental interspecies transmission studies of scrapie, CWD, and TME into cattle is the observation that the PrP^d tissue distribution in cattle remains essentially restricted to the CNS and, aside from the distinctions noted above regarding PrP^d immunoreactivity distribution within the CNS, it is no more extensive than naturally occurring BSE in cattle.^{24–26,37,40} Importantly, cattle inoculated with TME,⁴⁰ scrapie,^{24–26} and CWD^{37,38,40} have no

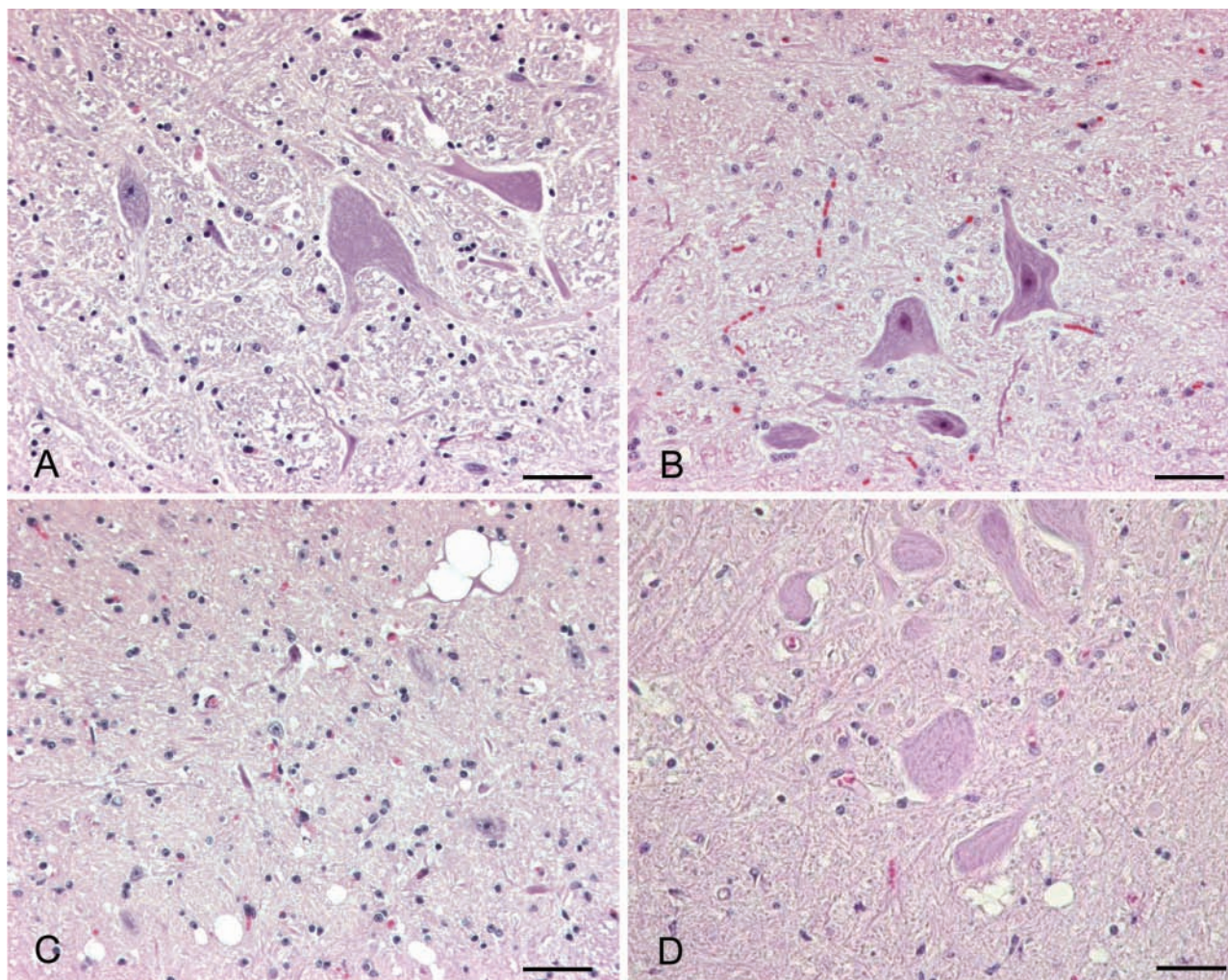

Figure 1. Brain; cattle. Sections of brainstem at the level of the obex from bovine affected with (A) chronic wasting disease (CWD); (B) scrapie; (C) transmissible mink encephalopathy (TME); and (D) bovine spongiform encephalopathy (BSE). Note absence of spongiform change in tissue from cattle inoculated with CWD or scrapie (A, B). Lesions consistent with spongiform encephalopathy, vacuolation of neuronal perikarya, and neuropil, are present in cattle inoculated with TME or naturally affected with BSE (C, D). Photomicrograph of BSE cattle tissue is from a previous publication.⁸⁶ Hematoxylin and eosin. Bar = 50 μ m.

evidence of a lymphoid or blood phase of PrP^d, which is a distinction from classical scrapie and CWD in their natural hosts. Although detectable PrP^d has been reported in the distal ileum following experimental oral BSE challenge in cattle and occasionally in the tonsil, nictitating membrane, or bone marrow,^{106,109} studies of naturally occurring clinical cases of BSE have found infectivity only in the CNS tissue using conventional mouse bioassays.¹² A recent experiment on bone marrow infectivity of cattle orally inoculated with BSE used IC inoculation of cattle as a bioassay with sternal bone marrow collected at 22, 26, 32, and 36 months after exposure and found no evidence of BSE in cattle 70–91 months post inoculation, suggesting that disease-causing BSE material in bone marrow is either a rare event or that it may be consistently present but at levels undetectable by

what is perhaps considered the most sensitive bioassay (i.e., IC inoculation of cattle).⁹⁷ The consistent detectable tissue distribution of PrP^d in cattle experimentally inoculated with BSE, TME, CWD, or scrapie is essentially restricted to the bovine nervous system,^{24–26,37,38,40,42,94} as has been reported in naturally occurring cases of BSE.¹⁷ Bovine tissue infectivity studies in transgenic mice that are highly sensitive to BSE have confirmed the essential restriction of infectivity to the nervous system in clinically diseased BSE cattle.¹⁷ Collectively, these results indicate that the distribution of PrP^d of BSE in cattle is fundamentally different from TSEs in sheep, cervids, or mice.¹⁷ In contrast, sheep and cervids appear to have extensive lymphoid tissue involvement with PrP^d deposition, regardless of the TSE with which they are inoculated.^{38,41,44,59} The only exceptions to this paradigm have been studies where

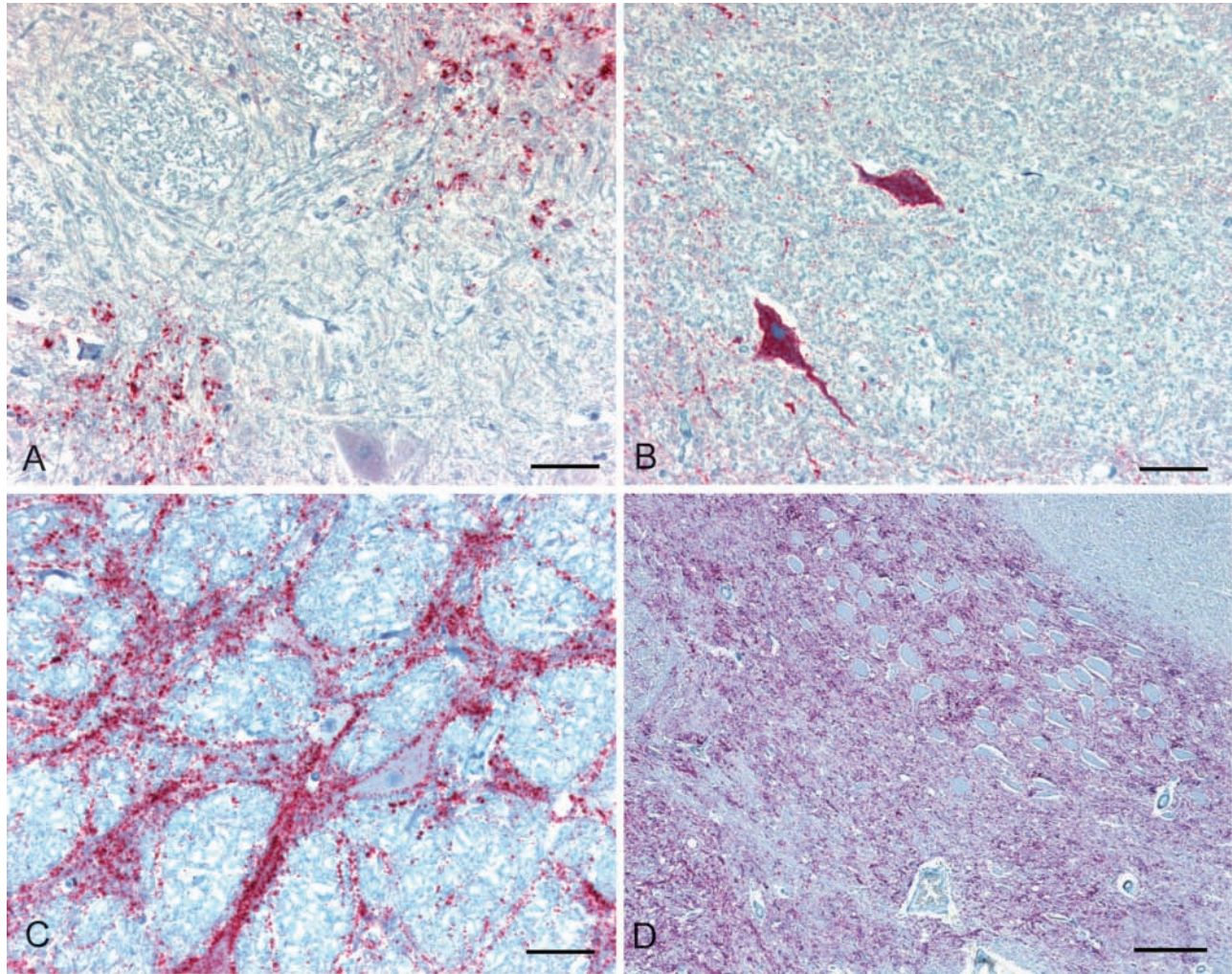

Figure 2. Brain; cattle. Immunohistochemical detection of PrP^d in sections of brainstem at the level of the obex from bovine affected with (A) chronic wasting disease (CWD; foci of PrP^d-labeling are present in neuropil. Note that PrP^d-labeling is virtually absent in and around neuron cell bodies); (B) scrapie (PrP^d-labeling is concentrated in neuronal perikarya and relatively scant in neuropil); (C) transmissible mink encephalopathy (TME); and (D) bovine spongiform encephalopathy (BSE; PrP^d – labeling is similar in both with neuropil and perineuronal localization prominent and lesser labeling present in neuronal perikarya). Photomicrograph of BSE immunohistochemistry labeling for PrP^d is from a previous publication.⁸⁶ Hematoxylin counterstain. Bar = 50 μm for CWD, scrapie, and TME; 100 μm for BSE.

lymphoid involvement in elk or European red deer experimentally inoculated with scrapie or BSE, respectively, was not observed.^{43,44,72} Up to 15% of elk with naturally occurring CWD show PrP^d in the CNS and not in the lymphoid tissues.⁹⁸

It can be concluded that the animal host, especially cattle, exerts considerable influence over the pathogenesis of a prion disease in terms of what tissues are involved and what can be seen in one animal species does not always extrapolate to another. In particular, no evidence exists to suggest that infectivity can be found in the blood of cattle with BSE as tested by bioassay of spleen and/or blood in bovinized transgenic mice,^{17,34} whereas lines of evidence exist that suggest that infectivity can be found in the blood of cervids with

CWD, scrapie in sheep, and vCJD in human beings. Whole blood transfusion studies in sheep using donor sheep with experimental BSE or with natural scrapie have shown that infectivity resides in the blood of sheep.^{51–54} Similarly, transmissibility by blood transfusion has been reported for deer with experimental CWD.⁷³

Differential diagnosis and conclusions

Over the past 20 years, several interspecies transmissibility studies of various endemic TSEs (scrapie, CWD, and TME) to various livestock hosts have now been completed. A limitation of the published research on experimental

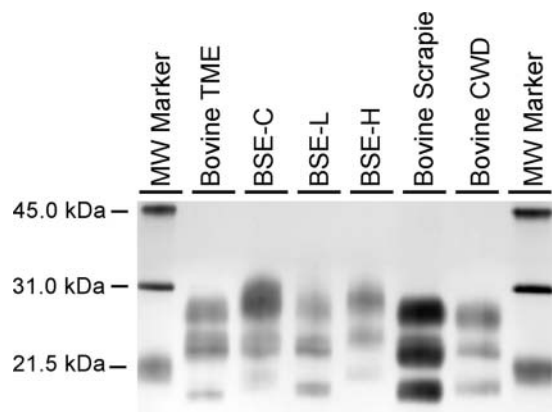

Figure 3. Western blot analysis of various transmissible spongiform encephalopathies (TSEs) in cattle using monoclonal antibody 6H4. Loading amount of brain homogenate is not constant to ensure sufficient signal intensity for each TSE. Bovine transmissible mink encephalopathy (TME), bovine scrapie, and bovine chronic wasting disease (CWD; mule deer) are all from experimental, intracranial inoculation cattle. The bovine spongiform encephalopathy (BSE)-C, BSE-L, and BSE-H are all naturally occurring BSE cases. The highest molecular weight band is generally referred to as the di-glycosylated band, the middle band as the monoglycosylated, and the lowest band as the unglycosylated band. BSE-H and BSE-C can be distinguished from each other and from all other TSEs in cattle by a combination of the molecular weight of the unglycosylated band (<21.5 kDa band) and the intensity of the diglycosylated band (approximately 31.0 kDa) with respect to the other 2 bands. Bovine TME and BSE-L are not distinguishable from each other by Western blot but can be distinguished from BSE-C, BSE-H, bovine scrapie, and bovine CWD. Similarly, bovine scrapie and bovine CWD cannot be distinguished by Western blot but are clearly different from bovine TME, BSE L, BSE-C, and BSE-H. Bovine CWD (mule deer) and bovine CWD (white-tailed deer) are indistinguishable by Western blot (data not shown).

interspecies TSE transmissions to cattle is the possibility that IC inoculation results in the various clinical, histological, and diagnostic test differences observed between scrapie and CWD in cattle versus BSE. However, arguing against those findings being an artifact of the experimental design is the fact that oral challenge studies with both CWD and scrapie into cattle have failed to cause a TSE, and the differences in pathology, IHC, and Western blot that have been observed are in keeping with a species barrier for cattle against these two prion diseases. Moreover, the similarities of experimental BSE transmission to mink by oral or IC challenge support the IC route as a valid experimental approach.⁸⁷ A brief description of clinical, histopathological, and immunohistochemical findings, and molecular phenotype in cattle is summarized in Table 1. Figure 1 illustrates histological changes in the brain of cattle with the selected TSEs. Figure 2 illustrates the immunohistochemical

immunoreactivity differences of cattle from these same studies and Figure 3 illustrates the Western blot molecular profile differences. Although the scrapie and CWD transmission to cattle studies failed to reproduce a prion disease exactly like BSE, they are important in that no reported bovine TSE cases to date appear similar to experimental CWD or scrapie in cattle, thus providing evidence that cattle seem naturally resistant to CWD and scrapie. In contrast to cattle-passaged scrapie and CWD, which are phenotypically distinct from BSE in the natural host, cattle-passaged TME shows intriguing phenotypic similarities with the L-type BSE. It is critical to note these findings give further scientific assurance that the confirmatory histological, immunohistochemical and Western blot tests employed in the current international TSEs surveillance programs are capable of detecting different prion strains in cattle and would implicate their origin, should such a cross-species transmission occur naturally in the future. Finally, these studies provide valuable confirmatory information regarding the range of tissues to include as specified risk material and have established an archive of tissues available to the greater scientific community for prion research.

Acknowledgements

The authors thank Dr. S. Mark Hall (Pathobiology Laboratory, National Veterinary Service Laboratory, USDA, Animal and Plant Health Inspection Agency, Ames, Iowa) for providing the images of BSE in Figures 1 and 2, and Kevin Hassal for Western blot technical support on Figure 3. Amir N. Hamir and Marcus E. Kehrli, Jr. contributed equally in the preparation of this manuscript. USDA is an equal opportunity provider and employer.

Declaration of conflicting interests

The authors declared that they had no conflicts of interest with respect to their authorship or the publication of this article.

Funding

The authors declared that they received no financial support for their research and/or authorship of this article.

References

1. Arnold ME, Wilesmith JW: 2004, Estimation of the age-dependent risk of infection to BSE of dairy cattle in Great Britain. *Prev Vet Med* 66:35–47.
2. Austbo L, Espenes A, Olsaker I, et al.: 2006, Lymphoid follicles of the ileal Peyer's patch of lambs express low levels of PrP, as demonstrated by quantitative real-time RT-PCR on microdissected tissue compartments, in situ hybridization and immunohistochemistry. *J Gen Virol* 87: 3463–3471.
3. Baeten LA, Powers BE, Jewell JE, et al.: 2007, A natural case of chronic wasting disease in a free-ranging moose (*Alces alces shirasi*). *J Wildl Dis* 43:309–314.
4. Baron GS, Wehrly K, Dorward DW, et al.: 2002, Conversion of raft associated prion protein to the protease-resistant state

- requires insertion of PrP-res (PrP^{Sc}) into contiguous membranes. *EMBO J* 21:1031–1040.
5. Baron T, Bencsik A, Biacabe AG, et al.: 2007, Phenotypic similarity of transmissible mink encephalopathy in cattle and L-type bovine spongiform encephalopathy in a mouse model. *Emerg Infect Dis* 13:1887–1894.
 6. Baron T, Biacabe AG, Arsac JN, et al.: 2007, Atypical transmissible spongiform encephalopathies (TSEs) in ruminants. *Vaccine* 25:5625–5630.
 7. Baron TG, Biacabe AG, Bencsik A, Langeveld JP: 2006, Transmission of new bovine prion to mice. *Emerg Infect Dis* 12:1125–1128.
 8. Benestad SL, Sarradin P, Thu B, et al.: 2003, Cases of scrapie with unusual features in Norway and designation of a new type, Nor98. *Vet Rec* 153:202–208.
 9. Beringue V, Andreoletti O, Le Dur A, et al.: 2007, A bovine prion acquires an epidemic bovine spongiform encephalopathy strain-like phenotype on interspecies transmission. *J Neurosci* 27:6965–6971.
 10. Beringue V, Bencsik A, Le Dur A, et al.: 2006, Isolation from cattle of a prion strain distinct from that causing bovine spongiform encephalopathy. *PLoS Pathog* 2:e112.
 11. Biacabe AG, Laplanche JL, Ryder S, Baron T: 2004, Distinct molecular phenotypes in bovine prion diseases. *EMBO Rep* 5:110–115.
 12. Bradley R: 1996, Experimental transmission of bovine spongiform encephalopathy. In: *Transmissible subacute spongiform encephalopathies: prion diseases*, ed. Court L, Dodet B, pp. 51–56. Elsevier, Amsterdam, The Netherlands.
 13. Bradley R: 1999, BSE transmission studies with particular reference to blood. *Dev Biol Stand* 99:35–40.
 14. Brown P, Cervenakova L: 2005, A prion lexicon (out of control). *Lancet* 365:122.
 15. Brunelle BW, Hamir AN, Baron T, et al.: 2007, Polymorphisms of the prion gene promoter region that influence classical bovine spongiform encephalopathy susceptibility are not applicable to other transmissible spongiform encephalopathies in cattle. *J Anim Sci* 85:3142–3147.
 16. Buschmann A, Gretzschel A, Biacabe AG, et al.: 2006, Atypical BSE in Germany—proof of transmissibility and biochemical characterization. *Vet Microbiol* 117:103–116.
 17. Buschmann A, Groschup MH: 2005, Highly bovine spongiform encephalopathy-sensitive transgenic mice confirm the essential restriction of infectivity to the nervous system in clinically diseased cattle. *J Infect Dis* 192:934–942.
 18. Capobianco R, Casalane C, Suardi S, et al.: 2007, Conversion of the BASE prion strain into the BSE strain: the origin of BSE? *PLoS Pathog* 3:e31.
 19. Casalane C, Caramelli M, Crescio MI, et al.: 2006, BSE immunohistochemical patterns in the brainstem: a comparison between UK and Italian cases. *Acta Neuropathol* 111: 444–449.
 20. Casalane C, Zanusso G, Acutis P, et al.: 2004, Identification of a second bovine amyloidotic spongiform encephalopathy: molecular similarities with sporadic Creutzfeldt-Jakob disease. *Proc Natl Acad Sci U S A* 101:3065–3070.
 21. Caughey B, Baron GS: 2002, Factors affecting interactions between prion protein isoforms. *Biochem Soc Trans* 30: 565–569.
 22. Clark WW, Hourrigan JL, Hadlow WJ: 1995, Encephalopathy in cattle experimentally infected with the scrapie agent. *Am J Vet Res* 56:606–612.
 23. Comoy EE, Casalane C, Lescoutra-Etcheagaray N, et al.: 2008, Atypical BSE (BASE) transmitted from asymptomatic aging cattle to a primate. *PLoS ONE* 3:e3017.
 24. Cutlip RC, Miller JM, Hamir AN, et al.: 2001, Resistance of cattle to scrapie by the oral route. *Can J Vet Res* 65: 131–132.
 25. Cutlip RC, Miller JM, Lehmkuhl HD: 1997, Second passage of a US scrapie agent in cattle. *J Comp Pathol* 117: 271–275.
 26. Cutlip RC, Miller JM, Race RE, et al.: 1994, Intracerebral transmission of scrapie to cattle. *J Infect Dis* 169:814–820.
 27. De Bosschere H, Roels S, Vanopdenbosch E: 2004, Atypical case of bovine spongiform encephalopathy in an east-Flemish cow in Belgium. *Int J Appl Res Vet Med* 2:52–55.
 28. Dudas S, Yang J, Graham C, et al.: 2010, Molecular, biochemical and genetic characteristics of BSE in Canada. *PLoS ONE* 5:e10638.
 29. Eckroade RJ, Zu Rhein GM, Hanson RP: 1973, Transmissible mink encephalopathy in carnivores: clinical, light and electron microscopic studies in raccoons, skunks and ferrets. *J Wildl Dis* 9:229–240.
 30. Eckroade RJ, Zu Rhein GM, Marsh RF, Hanson RP: 1970, Transmissible mink encephalopathy: experimental transmission to the squirrel monkey. *Science* 169:1088–1090.
 31. Edgeworth JA, Gros N, Alden J, et al.: 2010, Spontaneous generation of mammalian prions. *Proc Natl Acad Sci U S A* 107:14402–14406.
 32. Ersdal C, Ulvund MJ, Espenes A, et al.: 2005, Mapping PrP^{Sc} propagation in experimental and natural scrapie in sheep with different PrP genotypes. *Vet Pathol* 42:258–274.
 33. Espenes A, Press CM, Landsverk T, et al.: 2006, Detection of PrP^{Sc} in rectal biopsy and necropsy samples from sheep with experimental scrapie. *J Comp Pathol* 134:115–125.
 34. Espinosa JC, Morales M, Castilla J, et al.: 2007, Progression of prion infectivity in asymptomatic cattle after oral bovine spongiform encephalopathy challenge. *J Gen Virol* 88: 1379–1383.
 35. Fediaevsky A, Gasqui P, Calavas D, Ducrot C: 2010, Discrepant epidemiological patterns between classical and atypical scrapie in sheep flocks under French TSE control measures. *Vet J* 185:338–340.
 36. Greenlee JJ, Hamir AN, West Greenlee MH: 2006, Abnormal prion accumulation associated with retinal pathology in experimentally inoculated scrapie-affected sheep. *Vet Pathol* 43:733–739.

37. Hamir AN, Cutlip RC, Miller JM, et al.: 2001, Preliminary findings on the experimental transmission of chronic wasting disease agent of mule deer to cattle. *J Vet Diagn Invest* 13:91–96.
38. Hamir AN, Kunkle RA, Cutlip RC, et al.: 2005, Experimental transmission of chronic wasting disease agent from mule deer to cattle by the intracerebral route. *J Vet Diagn Invest* 17:276–281.
39. Hamir AN, Kunkle RA, Miller JM, et al.: 2006, Experimental second passage of chronic wasting disease (CWD^{mule deer}) agent to cattle. *J Comp Pathol* 134:63–69.
40. Hamir AN, Kunkle RA, Miller JM, et al.: 2006, First and second cattle passage of transmissible mink encephalopathy by intracerebral inoculation. *Vet Pathol* 43:118–126.
41. Hamir AN, Kunkle RA, Miller JM, Hall SM: 2006, Abnormal prion protein in ectopic lymphoid tissue in a kidney of an asymptomatic white-tailed deer experimentally inoculated with the agent of chronic wasting disease. *Vet Pathol* 43:367–369.
42. Hamir AN, Miller JM, Cutlip RC: 2004, Failure to detect prion protein (PrP^{Sc}) by immunohistochemistry in striated muscle tissues of animals experimentally inoculated with agents of transmissible spongiform encephalopathy. *Vet Pathol* 41:78–81.
43. Hamir AN, Miller JM, Cutlip RC, et al.: 2003, Preliminary observations on the experimental transmission of scrapie to elk (*Cervus elaphus nelsoni*) by intracerebral inoculation. *Vet Pathol* 40:81–85.
44. Hamir AN, Miller JM, Cutlip RC, et al.: 2004, Transmission of sheep scrapie to elk (*Cervus elaphus nelsoni*) by intracerebral inoculation: final outcome of the experiment. *J Vet Diagn Invest* 16:316–321.
45. Hamir AN, Miller JM, Kunkle RA, et al.: 2007, Susceptibility of cattle to first-passage intracerebral inoculation with chronic wasting disease agent from white-tailed deer. *Vet Pathol* 44:487–493.
46. Heggebo R, Gonzalez L, Press CM, et al.: 2003, Disease-associated PrP in the enteric nervous system of scrapie-affected Suffolk sheep. *J Gen Virol* 84:1327–1338.
47. Heggebo R, Press CM, Gunnes G, et al.: 2000, Distribution of prion protein in the ileal Peyer's patch of scrapie-free lambs and lambs naturally and experimentally exposed to the scrapie agent. *J Gen Virol* 81:2327–2337.
48. Heggebo R, Press CM, Gunnes G, et al.: 2002, Distribution and accumulation of PrP in gut-associated and peripheral lymphoid tissue of scrapie-affected Suffolk sheep. *J Gen Virol* 83:479–489.
49. Heggebo R, Press CM, Gunnes G, et al.: 2003, Detection of PrP^{Sc} in lymphoid tissues of lambs experimentally exposed to the scrapie agent. *J Comp Pathol* 128:172–181.
50. Hopp P, Omer MK, Heier BT: 2006, A case-control study of scrapie Nor98 in Norwegian sheep flocks. *J Gen Virol* 87:3729–3736.
51. Houston EF, Gravenor MB: 2003, Clinical signs in sheep experimentally infected with scrapie and BSE. *Vet Rec* 152: 333–334.
52. Houston F, Foster JD, Chong A, et al.: 2000, Transmission of BSE by blood transfusion in sheep. *Lancet* 356:999–1000.
53. Houston F, McCutcheon S, Goldmann W, et al.: 2008, Prion diseases are efficiently transmitted by blood transfusion in sheep. *Blood* 112:4739–4745.
54. Hunter N, Foster J, Chong A, et al.: 2002, Transmission of prion diseases by blood transfusion. *J Gen Virol* 83:2897–2905.
55. Jacobs JG, Langeveld JP, Biacabe AG, et al.: 2007, Molecular discrimination of atypical bovine spongiform encephalopathy strains from a geographical region spanning a wide area in Europe. *J Clin Microbiol* 45:1821–1829.
56. Jeffrey M, Gonzalez L: 2004, Pathology and pathogenesis of bovine spongiform encephalopathy and scrapie. *Curr Top Microbiol Immunol* 284:65–97.
57. Jeffrey M, Gonzalez L: 2007, Classical sheep transmissible spongiform encephalopathies: pathogenesis, pathological phenotypes and clinical disease. *Neuropathol Appl Neurobiol* 33:373–394.
58. Jeffrey M, Gonzalez L, Espenes A, et al.: 2006, Transportation of prion protein across the intestinal mucosa of scrapie-susceptible and scrapie-resistant sheep. *J Pathol* 209:4–14.
59. Jeffrey M, Martin S, Gonzalez L, et al.: 2001, Differential diagnosis of infections with the bovine spongiform encephalopathy (BSE) and scrapie agents in sheep. *J Comp Pathol* 125:271–284.
60. Jeffrey M, McGovern G, Martin S, et al.: 2000, Cellular and sub-cellular localisation of PrP in the lymphoreticular system of mice and sheep. *Arch Virol Suppl* 16:23–38.
61. Kimberlin RH: 1992, Bovine spongiform encephalopathy. *Rev Sci Tech* 11:347–489.
62. Kimberlin RH: 1993, Bovine spongiform encephalopathy: an appraisal of the current epidemic in the United Kingdom. *Intervirology* 35:208–218.
63. Kong Q, Zheng M, Casalone C, et al.: 2008, Evaluation of the human transmission risk of an atypical bovine spongiform encephalopathy prion strain. *J Virol* 82:3697–3701.
64. Konold T, Lee YH, Stack MJ, et al.: 2006, Different prion disease phenotypes result from inoculation of cattle with two temporally separated sources of sheep scrapie from Great Britain. *BMC Vet Res* 2:31.
65. Lauren J, Gimbel DA, Nygaard HB, et al.: 2009, Cellular prion protein mediates impairment of synaptic plasticity by amyloid-beta oligomers. *Nature* 457:1128–1132.
66. Le Dur A, Beringue V, Andreoletti O, et al.: 2005, A newly identified type of scrapie agent can naturally infect sheep with resistant PrP genotypes. *Proc Natl Acad Sci U S A* 102:16031–16036.
67. Legname G, Baskakov IV, Nguyen HO, et al.: 2004, Synthetic mammalian prions. *Science* 305:673–676.
68. Lombardi G, Casalone C, D' Angelo A, et al.: 2008, Intra-species transmission of BASE induces clinical dullness and amyotrophic changes. *PLoS Pathog* 4:e1000075.

69. Marsh RF: 1972, Animal model of human disease: Kuru, Creutzfeldt-Jakob disease (slow virus infections). Animal model: transmissible mink encephalopathy, scrapie-like disease of mink. *Am J Pathol* 69:209–212.
70. Marsh RF, Bessen RA, Lehmann S, Hartsough GR: 1991, Epidemiological and experimental studies on a new incident of transmissible mink encephalopathy. *J Gen Virol* 72(pt 3): 589–594.
71. Marsh RF, Burger D, Eckroade R, et al.: 1969, A preliminary report on the experimental host range of the transmissible mink encephalopathy agent. *J Infect Dis* 120:713–719.
72. Martin S, Jeffrey M, Gonzalez L, et al.: 2009, Immunohistochemical and biochemical characteristics of BSE and CWD in experimentally infected European red deer (*Cervus elaphus elaphus*). *BMC Vet Res* 5:26.
73. Mathiason CK, Powers JG, Dahmes SJ, et al.: 2006, Infectious prions in the saliva and blood of deer with chronic wasting disease. *Science* 314:133–136.
74. Miller MW, Hobbs NT, Tavener SJ: 2006, Dynamics of prion disease transmission in mule deer. *Ecol Appl* 16:2208–2214.
75. Miller MW, Wild MA, Williams ES: 1998, Epidemiology of chronic wasting disease in captive Rocky Mountain elk. *J Wildl Dis* 34:532–538.
76. Miller MW, Williams ES, Hobbs NT, Wolfe LL: 2004, Environmental sources of prion transmission in mule deer. *Emerg Infect Dis* 10:1003–1006.
77. Nicholson EM, Brunelle BW, Richt JA, et al.: 2008, Identification of a heritable polymorphism in bovine PRNP associated with genetic transmissible spongiform encephalopathy: evidence of heritable BSE. *PLoS ONE* 3:e2912.
78. Peden AH, Ritchie DL, Head MW, Ironside JW: 2006, Detection and localization of PrP^{Sc} in the skeletal muscle of patients with variant, iatrogenic, and sporadic forms of Creutzfeldt-Jakob disease. *Am J Pathol* 168:927–935.
79. Polak MP, Zmudzinski JF, Jacobs JG, Langeveld JP: 2008, Atypical status of bovine spongiform encephalopathy in Poland: a molecular typing study. *Arch Virol* 153:69–79.
80. Press CM, Heggebo R, Espenes A: 2004, Involvement of gut-associated lymphoid tissue of ruminants in the spread of transmissible spongiform encephalopathies. *Adv Drug Deliv Rev* 56:885–899.
81. Prusiner SB: 1982, Novel proteinaceous infectious particles cause scrapie. *Science* 216:136–144.
82. Prusiner SB: 1998, Prions. *Proc Natl Acad Sci U S A* 95: 13363–13383.
83. Prusiner SB, Cochran SP, Alpers MP: 1985, Transmission of scrapie in hamsters. *J Infect Dis* 152:971–978.
84. Prusiner SB, Williams ES, Laplace JL, Sinagawa M: 2004, Scrapie, chronic wasting disease, and transmissible mink encephalopathy. In: *Prion biology and disease*, ed. Prusiner SB, 2nd ed., pp. 545–594. Cold Spring Harbor Laboratory Press, Cold Spring Harbor, NY.
85. Richt JA, Hall SM: 2008, BSE case associated with prion protein gene mutation. *PLoS Pathog* 4:e1000156.
86. Richt JA, Kunkle RA, Alt D, et al.: 2007, Identification and characterization of two bovine spongiform encephalopathy cases diagnosed in the United States. *J Vet Diagn Invest* 19:142–154.
87. Robinson MM, Hadlow WJ, Huff TP, et al.: 1994, Experimental infection of mink with bovine spongiform encephalopathy. *J Gen Virol* 75(pt 9):2151–2155.
88. Robinson MM, Hadlow WJ, Knowles DP, et al.: 1995, Experimental infection of cattle with the agents of transmissible mink encephalopathy and scrapie. *J Comp Pathol* 113: 241–251.
89. Saegerman C, Speybroeck N, Roels S, et al.: 2004, Decision support tools for clinical diagnosis of disease in cows with suspected bovine spongiform encephalopathy. *J Clin Microbiol* 42:172–178.
90. Schneider K, Fangerau H, Michaelsen B, Raab WH: 2008, The early history of the transmissible spongiform encephalopathies exemplified by scrapie. *Brain Res Bull* 77: 343–355.
91. Scott AC, Wells GA, Stack MJ, et al.: 1990, Bovine spongiform encephalopathy: detection and quantitation of fibrils, fibril protein (PrP) and vacuolation in brain. *Vet Microbiol* 23:295–304.
92. Simmons MM, Harris P, Jeffrey M, et al.: 1996, BSE in Great Britain: consistency of the neurohistopathological findings in two random annual samples of clinically suspect cases. *Vet Rec* 138:175–177.
93. Siso S, Doherr MG, Botteron C, et al.: 2007, Neuropathological and molecular comparison between clinical and asymptomatic bovine spongiform encephalopathy cases. *Acta Neuropathol* 114:501–508.
94. Siso S, Gonzalez L, Jeffrey M: 2010, Neuroinvasion in prion diseases: the roles of ascending neural infection and blood dissemination. *Interdiscip Perspect Infect Dis* 2010:747892.
95. Smith JD, Greenlee JJ, Hamir AN, Greenlee MH: 2009, Altered electroretinogram b-wave in a Suffolk sheep experimentally infected with scrapie. *Vet Rec* 165:179–181.
96. Smith JD, Greenlee JJ, Hamir AN, West Greenlee MH: 2008, Retinal cell types are differentially affected in sheep with scrapie. *J Comp Pathol* 138:12–22.
97. Sohn HJ, Lee YH, Green RB, et al.: 2009, Bone marrow infectivity in cattle exposed to the bovine spongiform encephalopathy agent. *Vet Rec* 164:272–273.
98. Spraker TR, Balachandran A, Zhuang D, O'Rourke KI: 2004, Variable patterns of distribution of PrP(CWD) in the obex and cranial lymphoid tissues of Rocky Mountain elk (*Cervus elaphus nelsoni*) with subclinical chronic wasting disease. *Vet Rec* 155:295–302.
99. Stack M, Focosi-Snyman R, Cawthraw S, et al.: 2009, Two unusual bovine spongiform encephalopathy cases detected in Great Britain. *Zoonoses Public Health* 56:376–383.
100. Stack MJ, Chaplin MJ, Clark J: 2002, Differentiation of prion protein glycoforms from naturally occurring sheep scrapie, sheep-passaged scrapie strains (CH1641 and SSBP1), bovine spongiform encephalopathy (BSE) cases and Romney and Cheviot breed sheep experimentally inoculated with BSE

- using two monoclonal antibodies. *Acta Neuropathol* 104: 279–286.
101. Sugiura K, Onodera T, Bradley R: 2009, Epidemiological features of the bovine spongiform encephalopathy epidemic in Japan. *Rev Sci Tech* 28:945–956.
102. Terry LA, Marsh S, Ryder SJ, et al.: 2003, Detection of disease-specific PrP in the distal ileum of cattle exposed orally to the agent of bovine spongiform encephalopathy. *Vet Rec* 152:387–392.
103. Tester S, Juillerat V, Doherr MG, et al.: 2009, Biochemical typing of pathological prion protein in aging cattle with BSE. *Virol J* 6:64.
104. Vidal E, Marquez M, Ordonez M, et al.: 2005, Comparative study of the PrP^{BSE} distribution in brains from BSE field cases using rapid tests. *J Virol Methods* 127:24–32.
105. Wells GA, Hawkins SA, Green RB, et al.: 1998, Preliminary observations on the pathogenesis of experimental bovine spongiform encephalopathy (BSE): an update. *Vet Rec* 142: 103–106.
106. Wells GA, Hawkins SA, Green RB, et al.: 1999, Limited detection of sternal bone marrow infectivity in the clinical phase of experimental bovine spongiform encephalopathy (BSE). *Vet Rec* 144:292–294.
107. Wells GA, Konold T, Arnold ME, et al.: 2007, Bovine spongiform encephalopathy: the effect of oral exposure dose on attack rate and incubation period in cattle. *J Gen Virol* 88:1363–1373.
108. Wells GA, Scott AC, Johnson CT, et al.: 1987, A novel progressive spongiform encephalopathy in cattle. *Vet Rec* 121:419–420.
109. Wells GA, Spiropoulos J, Hawkins SA, Ryder SJ: 2005, Pathogenesis of experimental bovine spongiform encephalopathy: pre-clinical infectivity in tonsil and observations on the distribution of lingual tonsil in slaughtered cattle. *Vet Rec* 156:401–407.
110. Wells GA, Wilesmith JW, McGill IS: 1991, Bovine spongiform encephalopathy: a neuropathological perspective. *Brain Pathol* 1:69–78.
111. Wells GAH, Wilesmith JW: 2004, Bovine spongiform encephalopathy and related diseases. *In*: Prion biology and disease, ed. Prusiner SB, 2nd ed., pp. 595–628. Cold Spring Harbor Laboratory Press, Cold Spring Harbor, NY.
112. Wilesmith JW, Ryan JB: 1997, Absence of BSE in the offspring of pedigree suckler cows affected by BSE in Great Britain. *Vet Rec* 141:250–251.
113. Wilesmith JW, Ryan JB, Atkinson MJ: 1991, Bovine spongiform encephalopathy: epidemiological studies on the origin. *Vet Rec* 128:199–203.
114. Wilesmith JW, Wells GA, Cranwell MP, Ryan JB: 1988, Bovine spongiform encephalopathy: epidemiological studies. *Vet Rec* 123:638–644.
115. Williams ES: 2005, Chronic wasting disease. *Vet Pathol* 42: 530–549.
116. Williams ES, Miller MW: 2002, Chronic wasting disease in deer and elk in North America. *Rev Sci Tech* 21:305–316.
117. Yamakawa Y, Hagiwara K, Nohtomi K, et al.: 2003, Atypical proteinase K-resistant prion protein (PrPres) observed in an apparently healthy 23-month-old Holstein steer. *Jpn J Infect Dis* 56:221–222.
118. Yuan J, Xiao X, McGeehan J, et al.: 2006, Insoluble aggregates and protease-resistant conformers of prion protein in uninfected human brains. *J Biol Chem* 281:34848–34858.
119. Zu Rhein GM, Eckroade R, Marsh RF: 1971, Experimental transmissible mink encephalopathy (TME) in mink, monkey, and hamster. Electron microscopic studies. *J Neuropathol Exp Neurol* 30:124.